# Impianto di largo diametro con rigenerazione contestuale

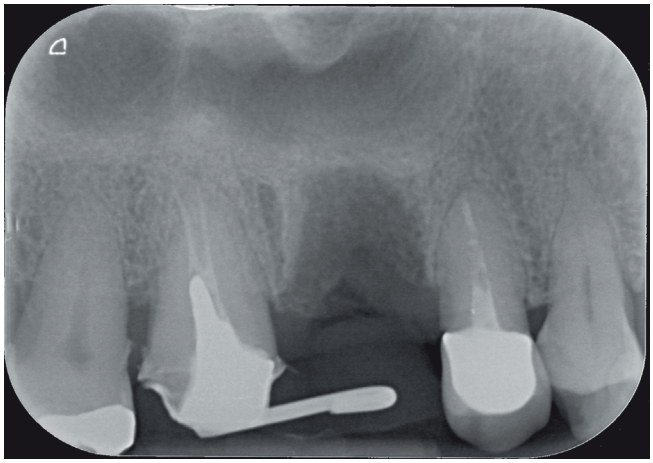

**1** - Difetto osseo post-estrattivo in zona 16

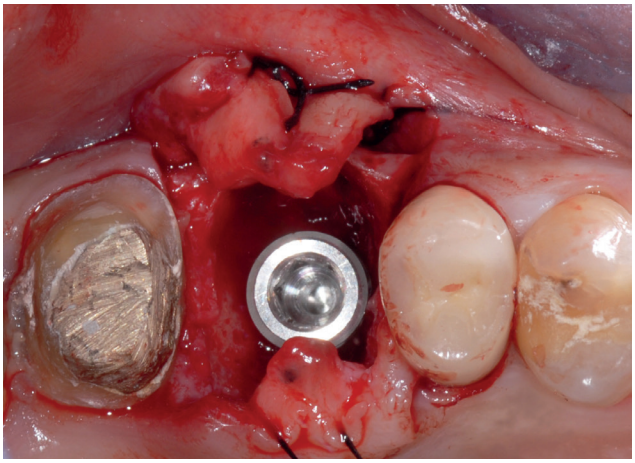

**2** - Inserimento impianto PRIME 5,9 x 10 mm in zona 16

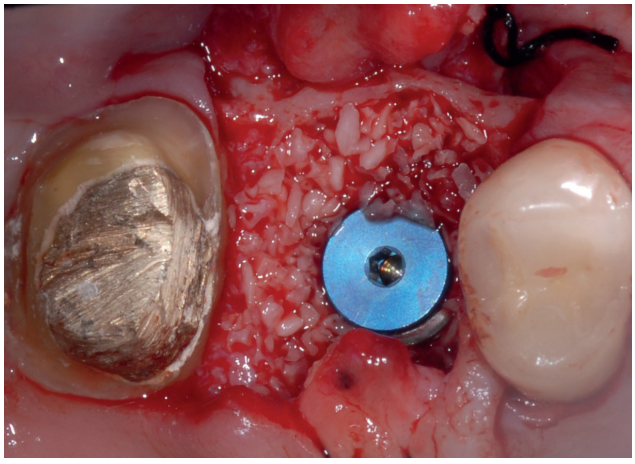

**3** - Zeppamento peri-implantare con osso eterologo granulare

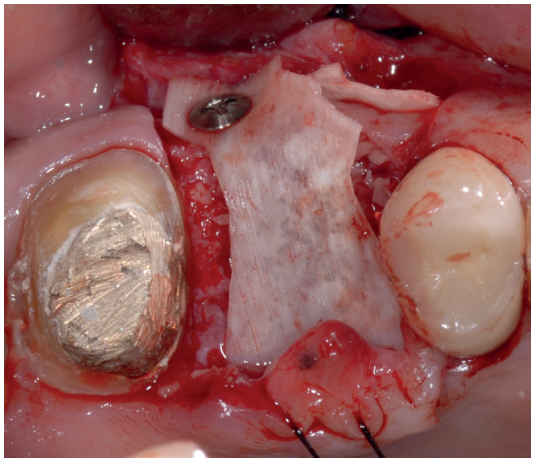

**4** - Chiusura 3d del difetto alveolare con membrana ossea corticale fissata con mini-viti

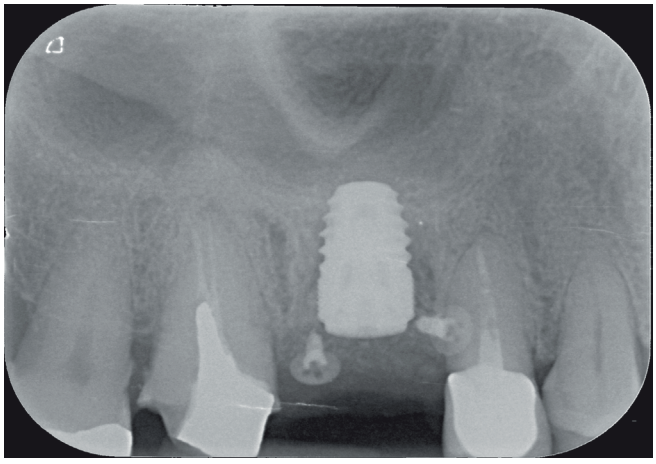

**5** - Rx post-operatoria

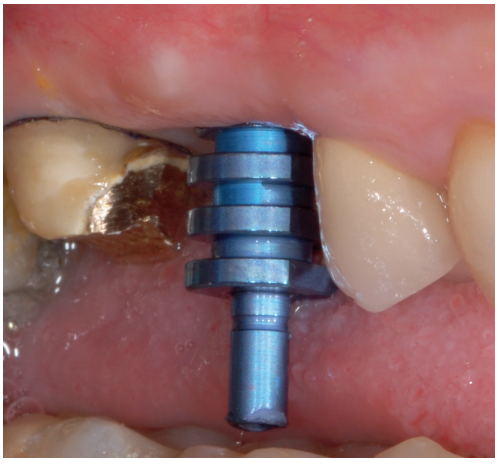

**6** - Rilevamento dell'impronta a distanza di 6 mesi dall'intervento

# Impianto di largo diametro con rigenerazione contestuale

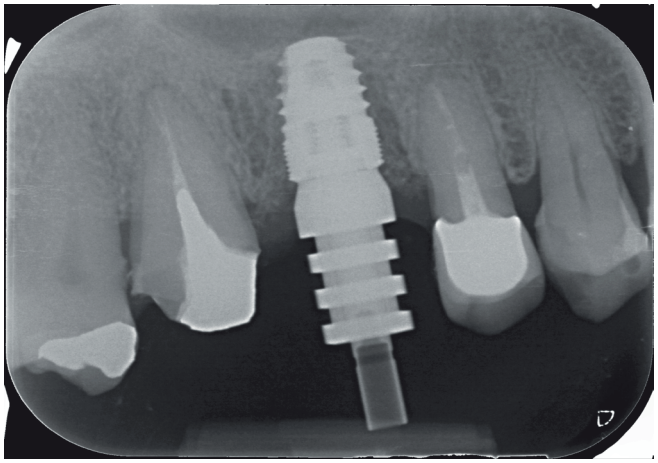

**7** - Rx per valutare in corretto alloggiamento del transfert pick up

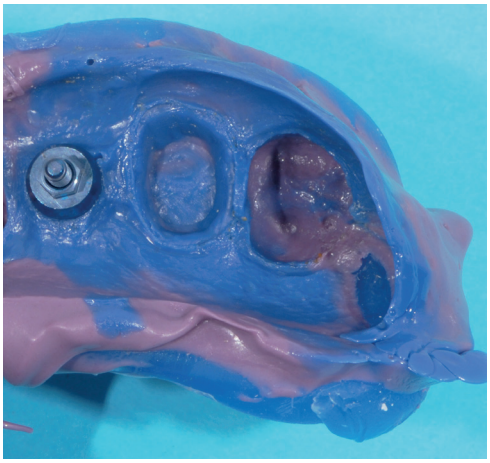

**8** - Impronta in polietere

**9** - Corona definitiva in metallo ceramica dell'impianto in zona 16

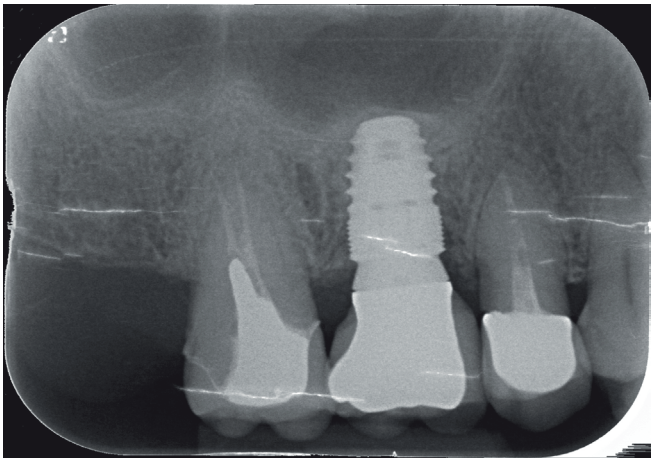

**10** - Rx di controllo